

# Imágenes normales del sistema músculo-esquelético



Cátedra de  
Diagnóstico y Terapéutica por Imágenes  
Facultad de Ciencias Médicas  
Universidad Nacional de La Plata

# Hombro Normal

trapecio

clavícula

supraespinoso

deltoides

subescapular

hemitórax

bíceps braquial

vasos axilares

Coronal



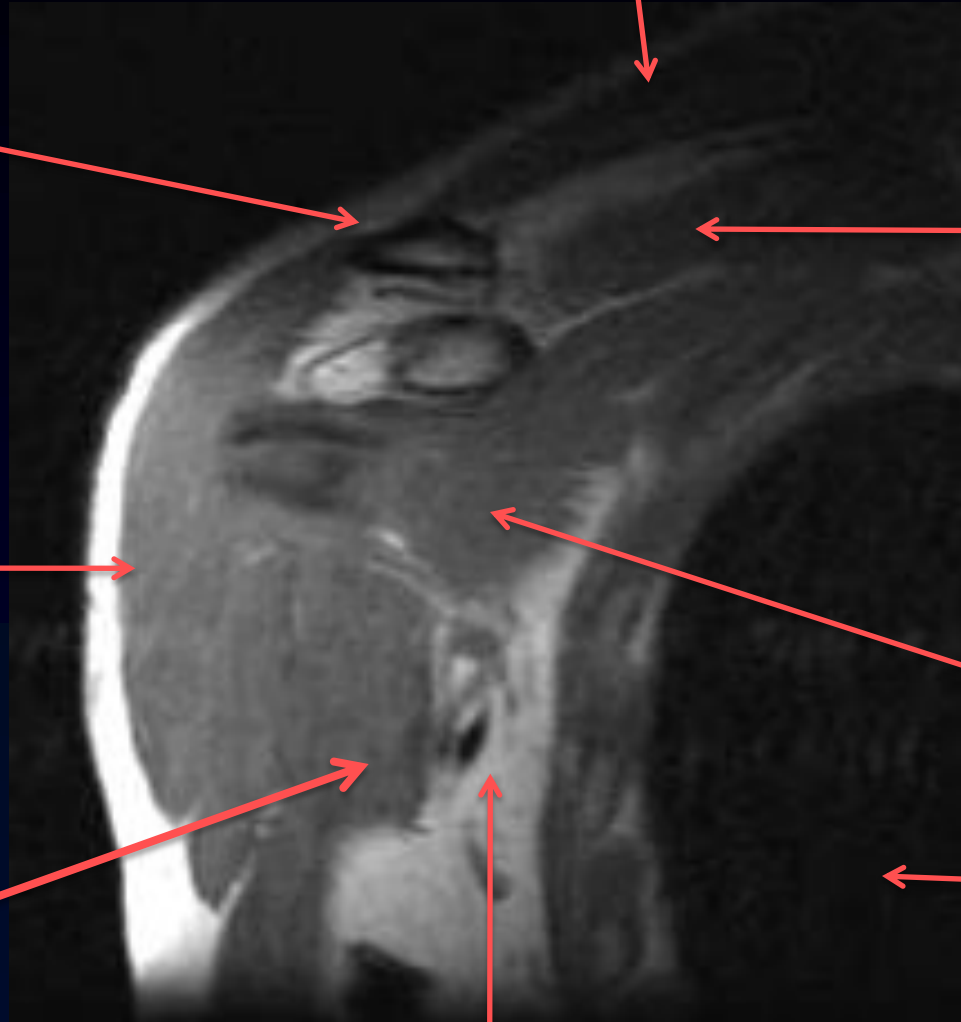

trapecio

clavícula

supraespinoso

deltoides

subescapular

biceps

vasos axilares

Coronal



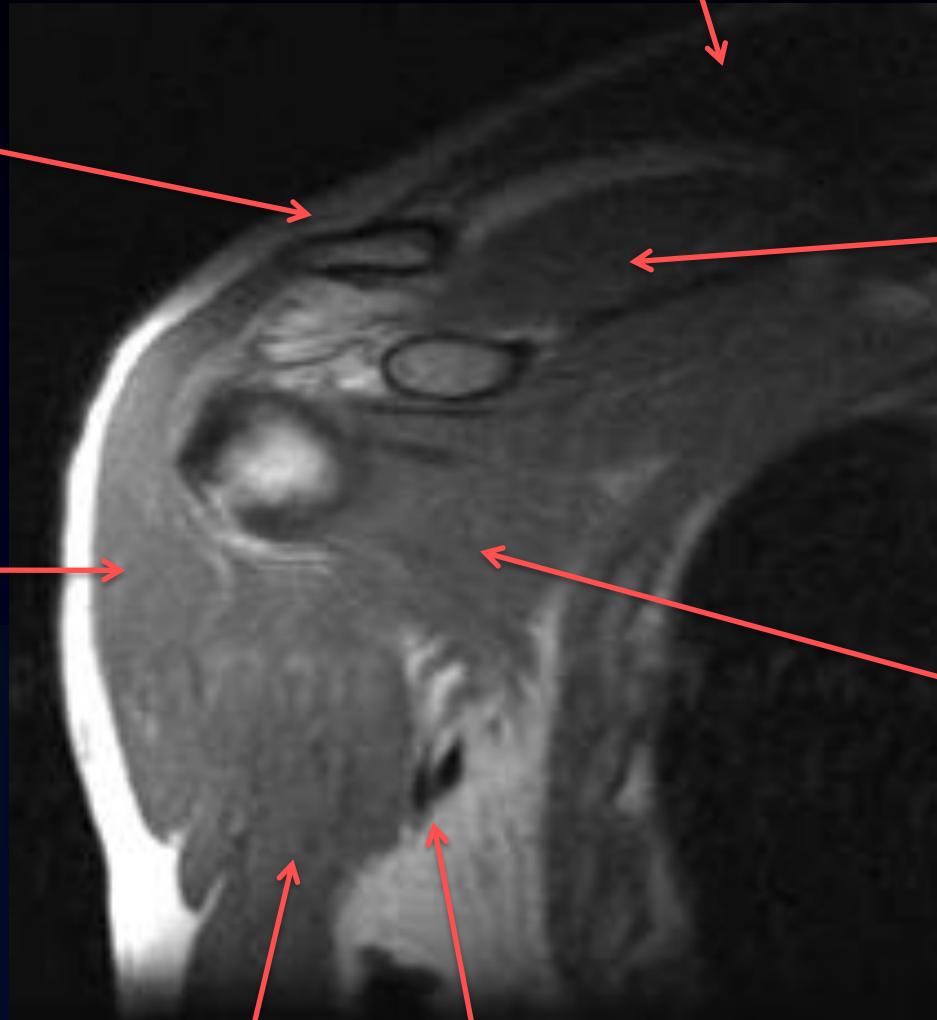

trapecio

clavícula

supraespinoso

deltoides

subescapular

biceps

redondo mayor

Coronal



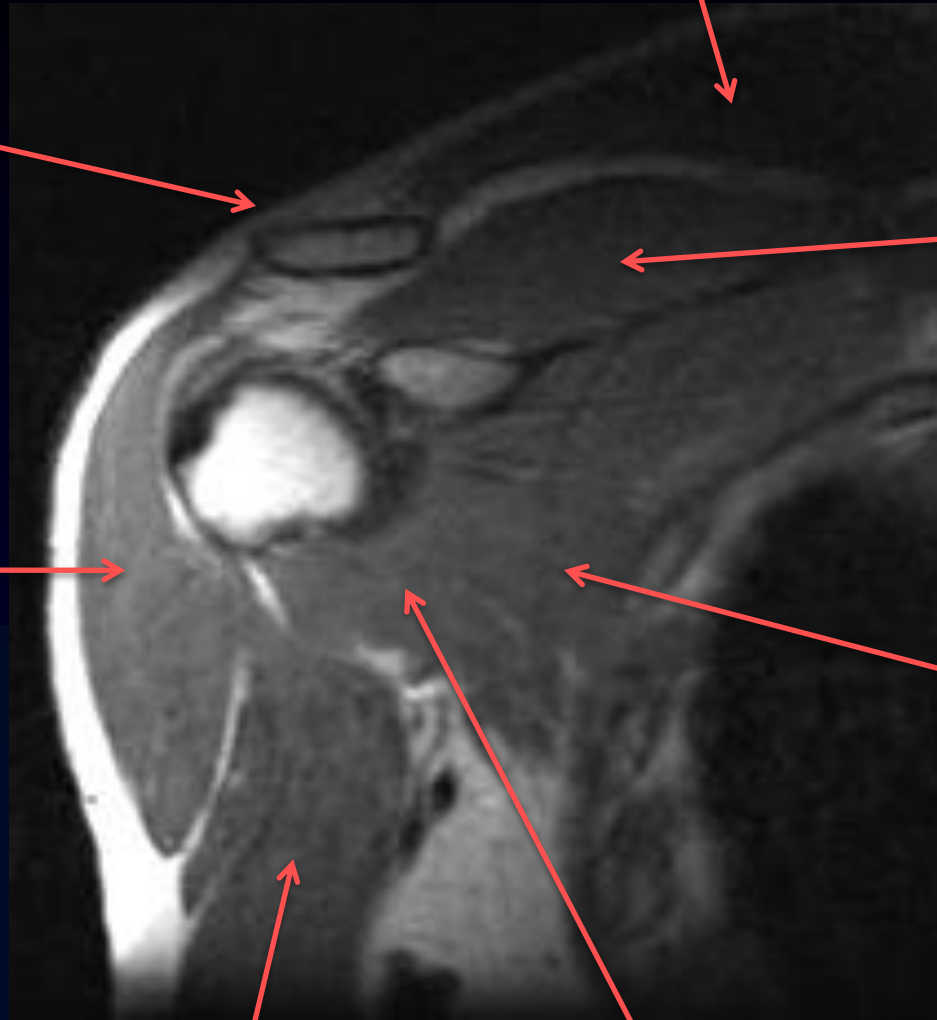

m. trapecio

clavícula

supraespinoso

deltoides

subescapular

biceps

redondo mayor

Coronal



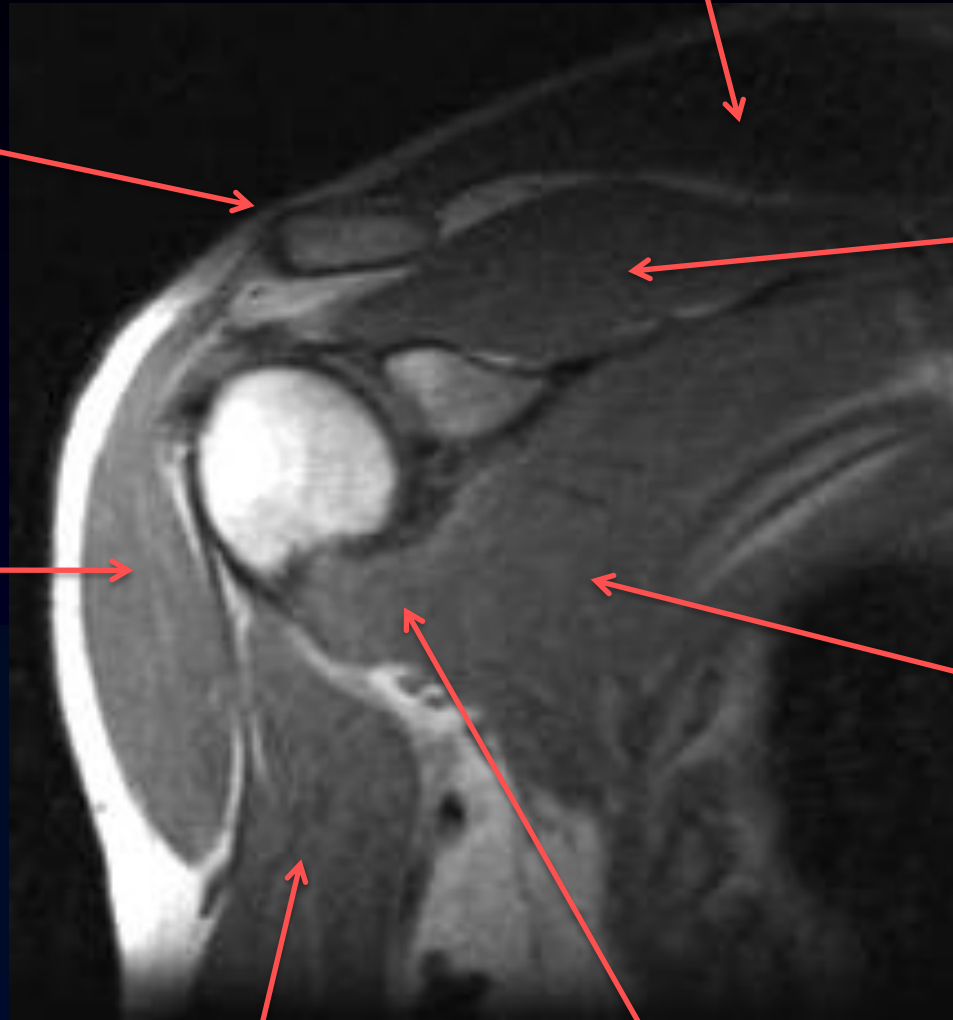

m. trapecio

clavícula

Rodete  
glenoideo o  
"laubrum"

supraespinoso

deltoides

subescapular

biceps

redondo mayor

Coronal



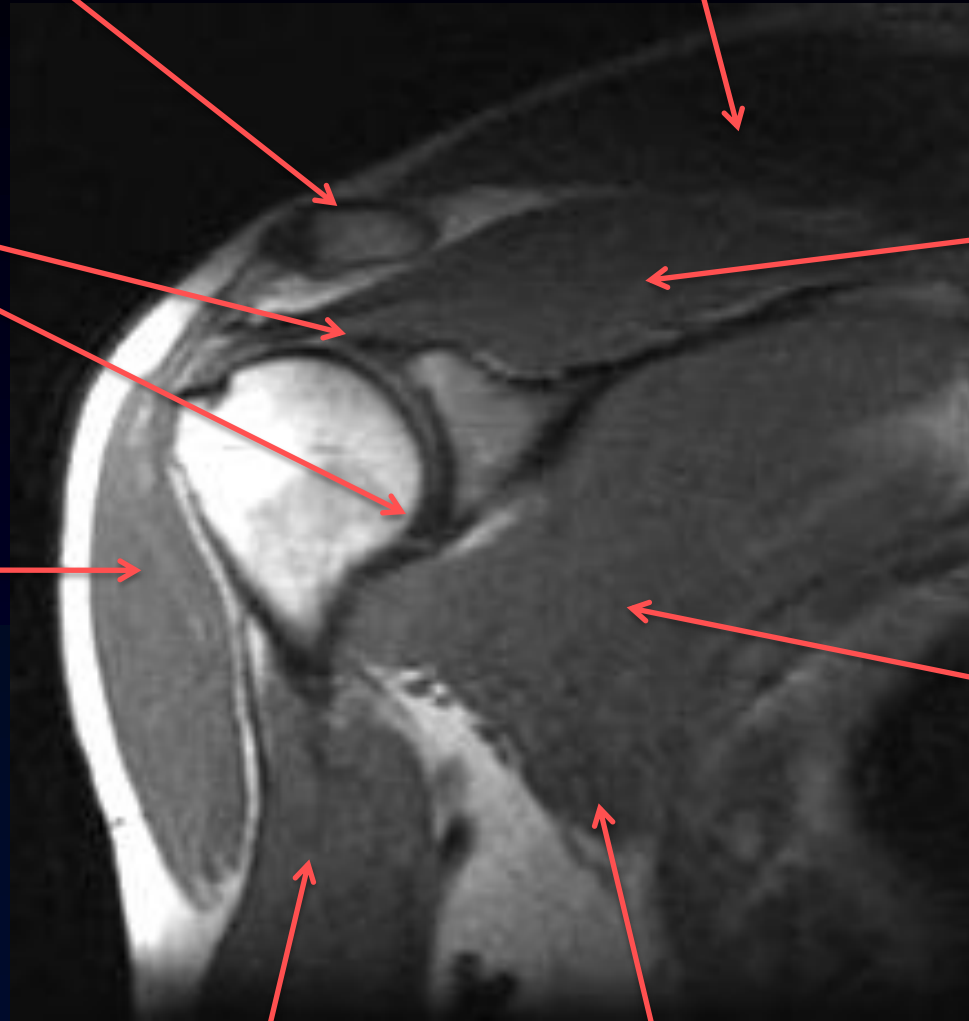

Rodete  
glenoideo o  
"laubrum"



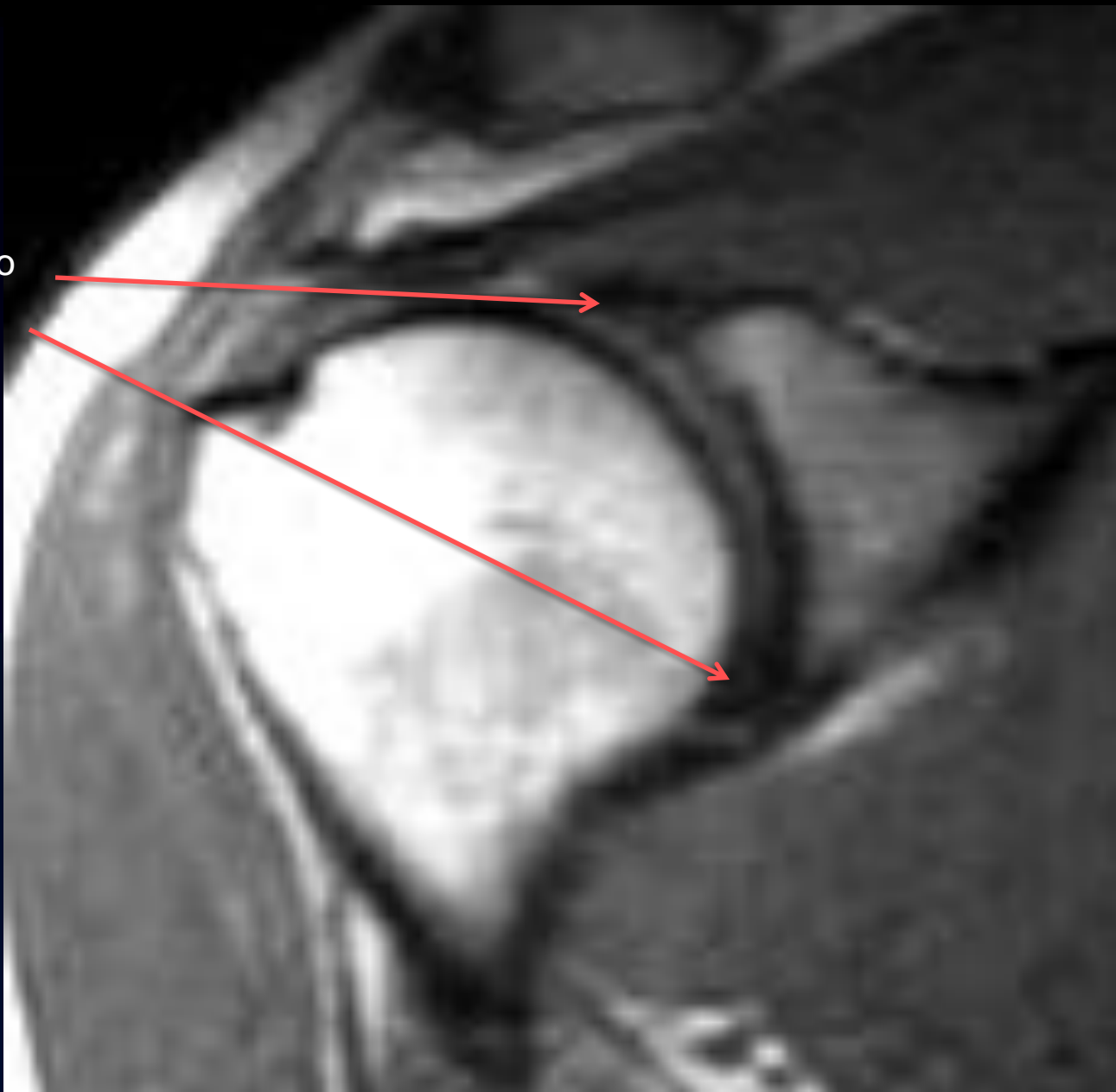

Coronal



m. trapecio

articulación acromioclavicular

acromion

tendón  
supraespinoso

deltoides

supraespinoso

subescapular

biceps



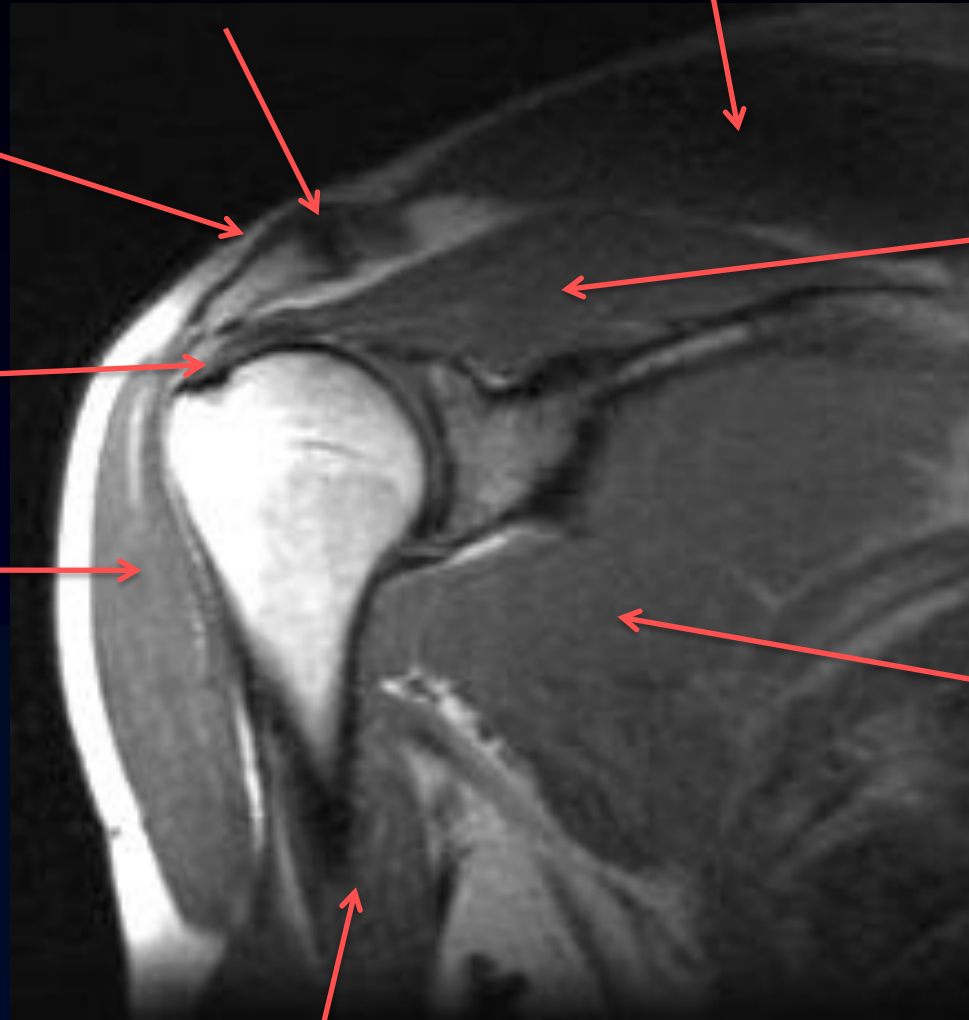

Coronal

trapecio

acromion

tendón  
supraespinoso

deltoides

supraespinoso

infraespinoso

subescapular

redondo mayor



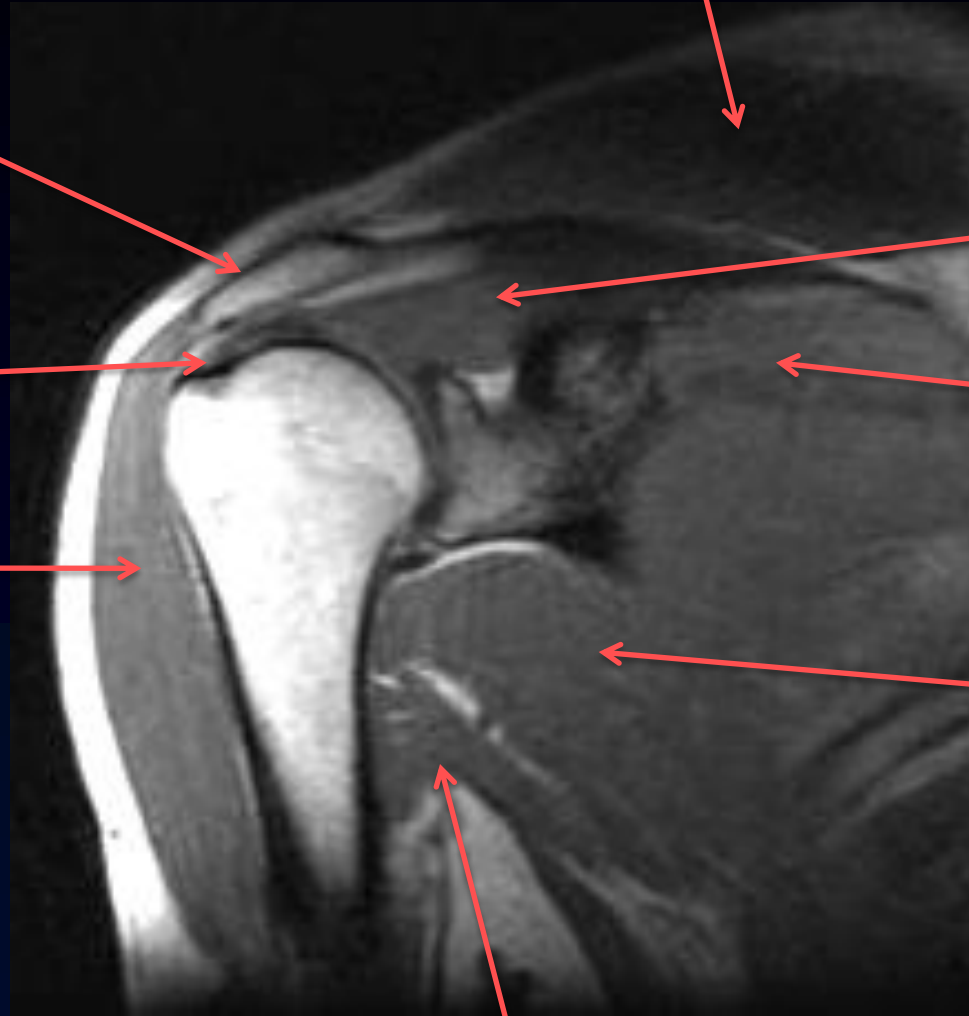

Coronal

trapecio

espina escapular

escápula

deltoides

infraespinoso

subescapular

redondo mayor

vasos axilares

Coronal

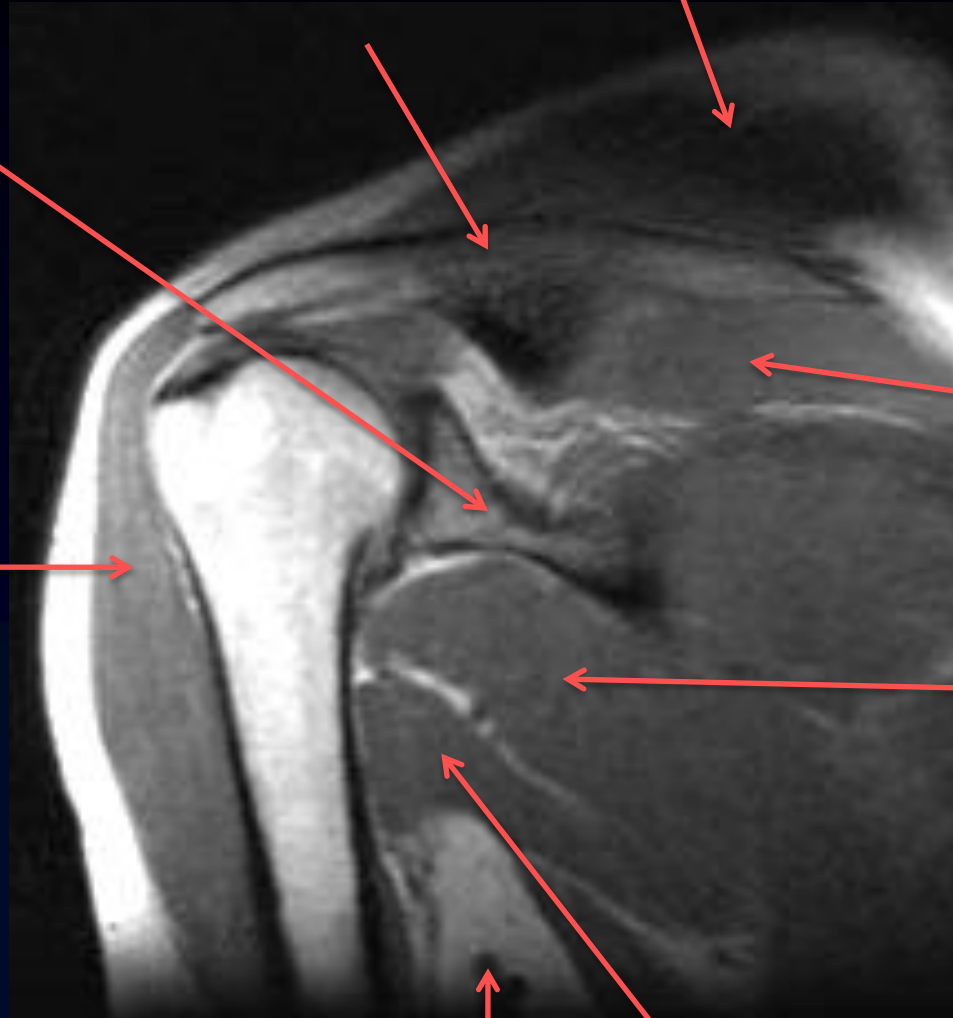

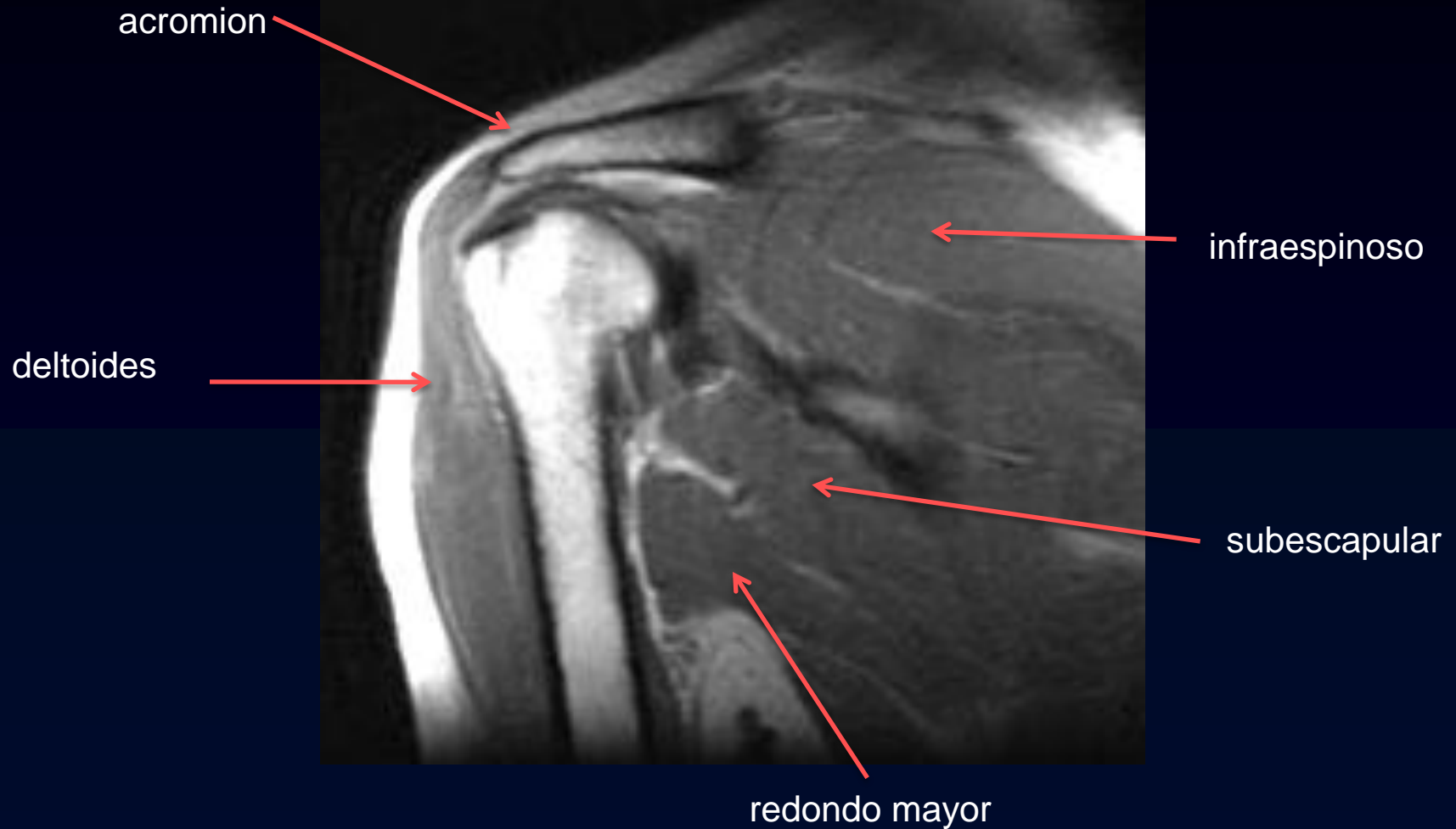

Coronal



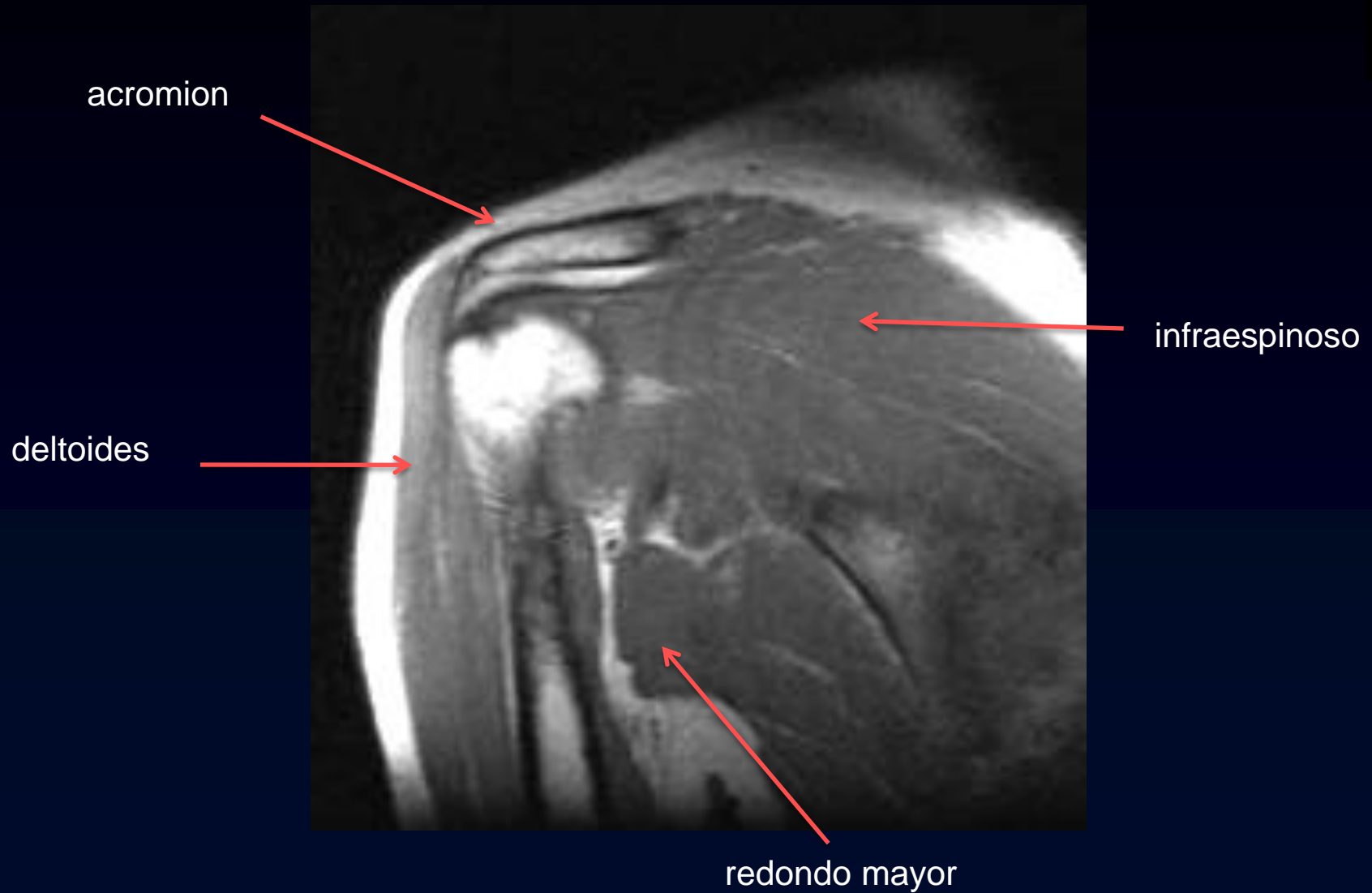

Coronal



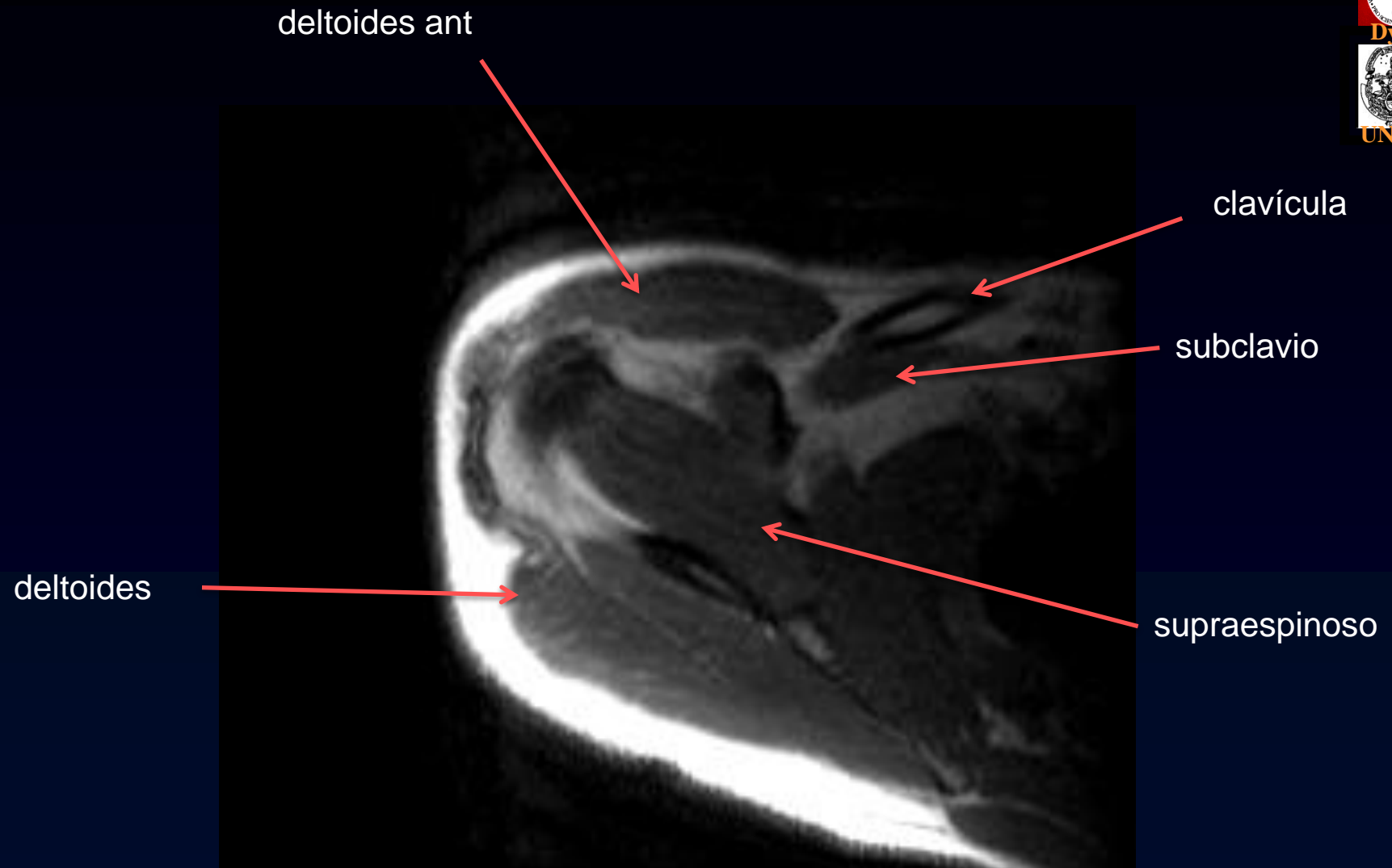

Axial

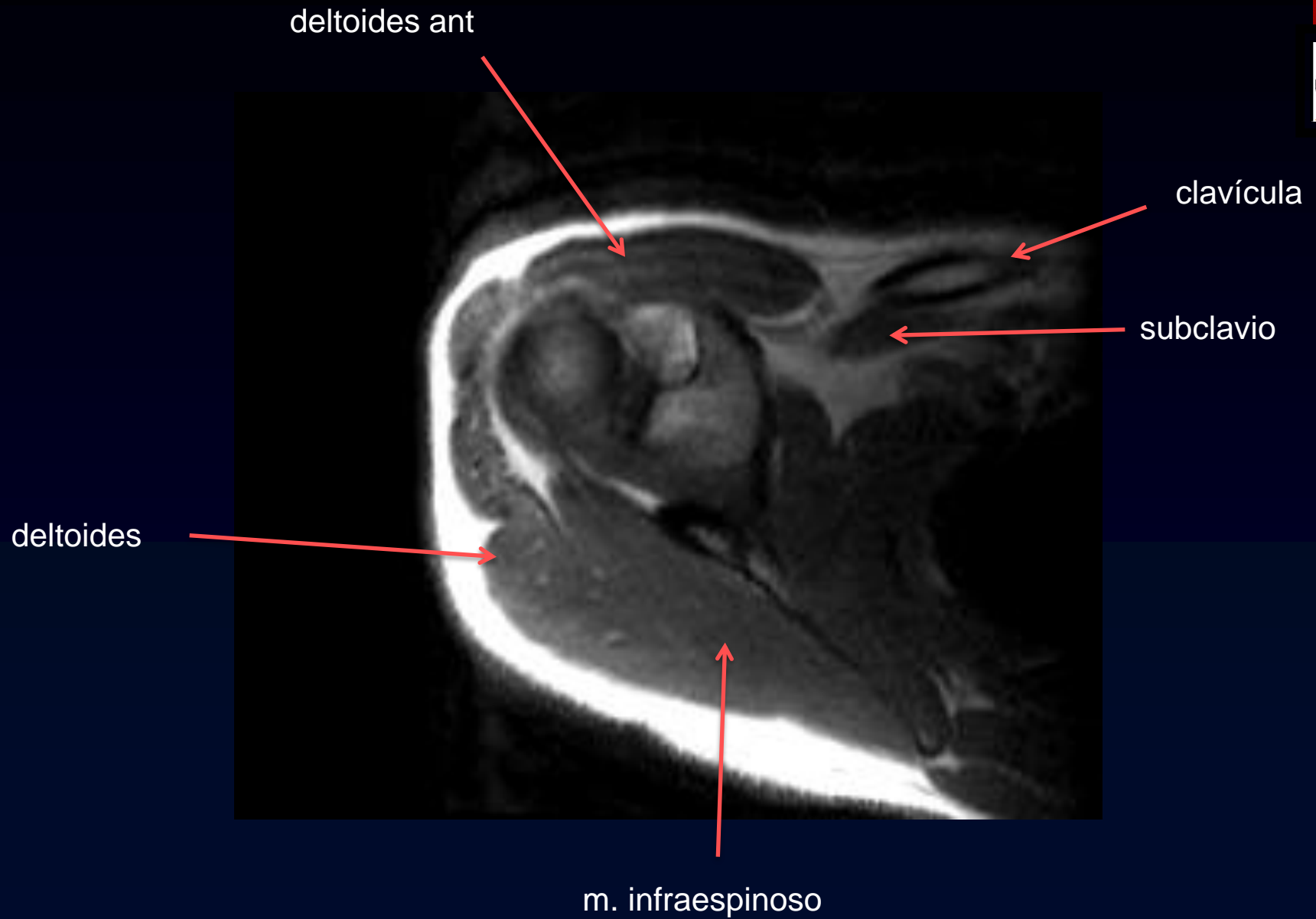

Axial

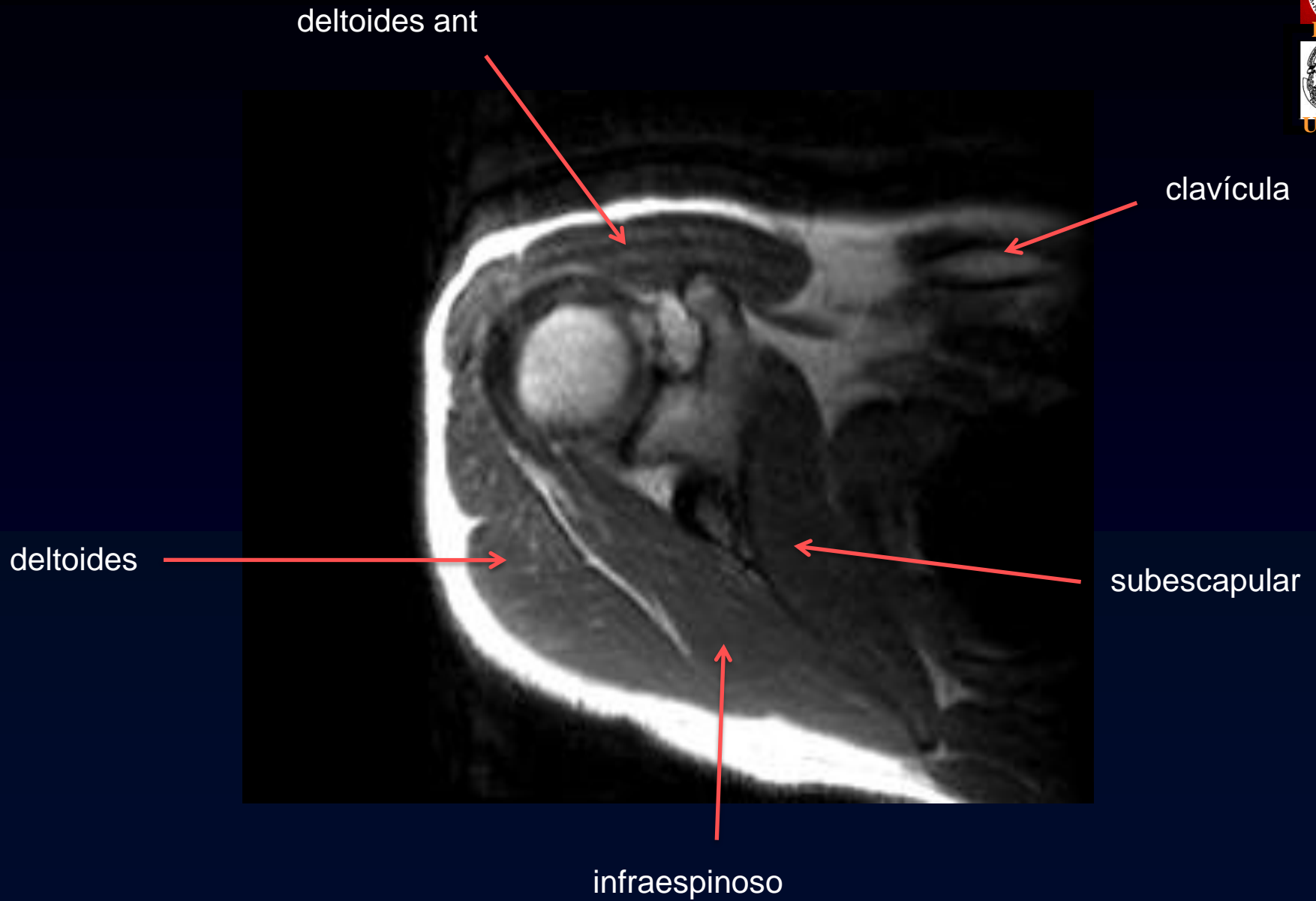

Axial





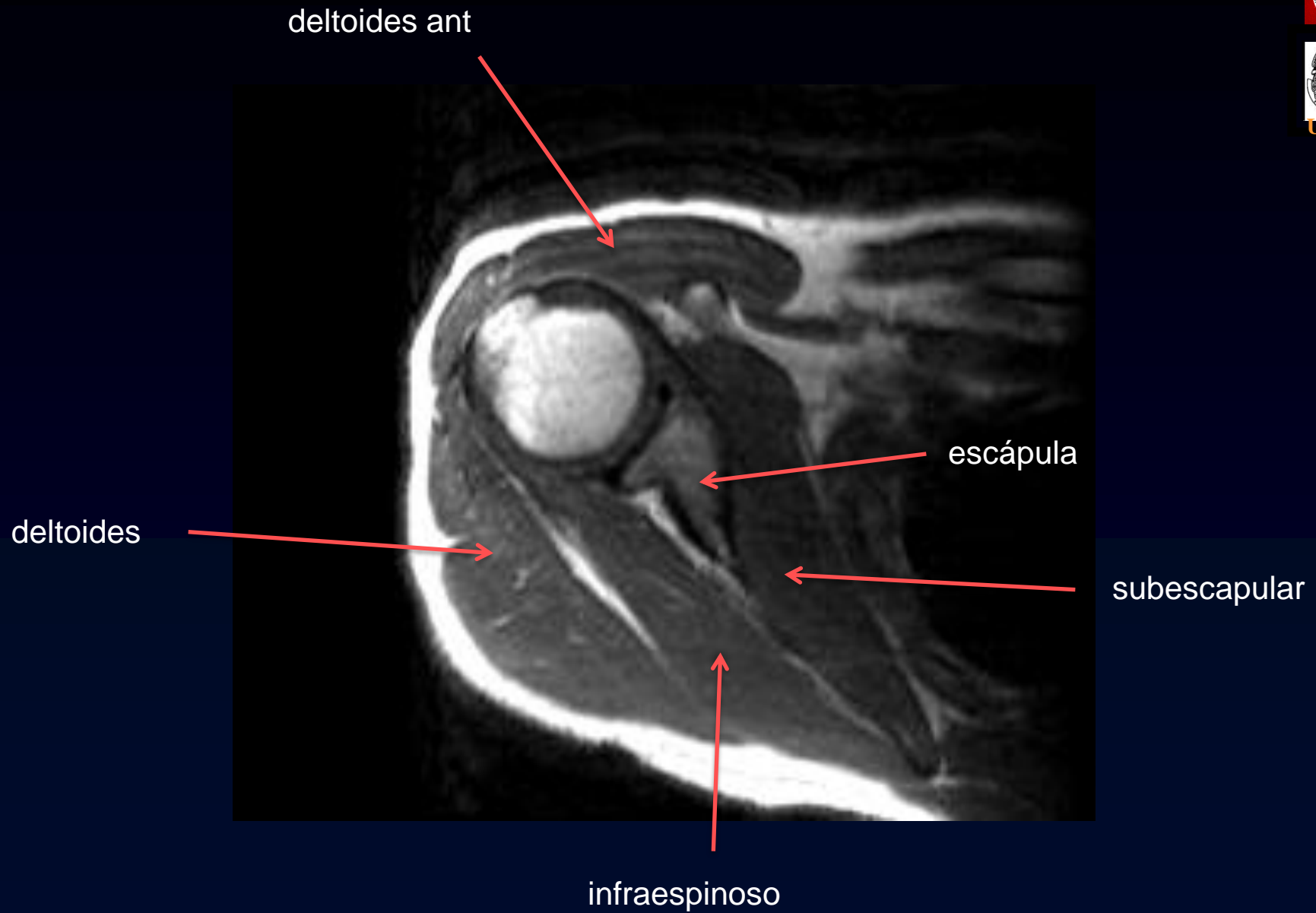

Axial

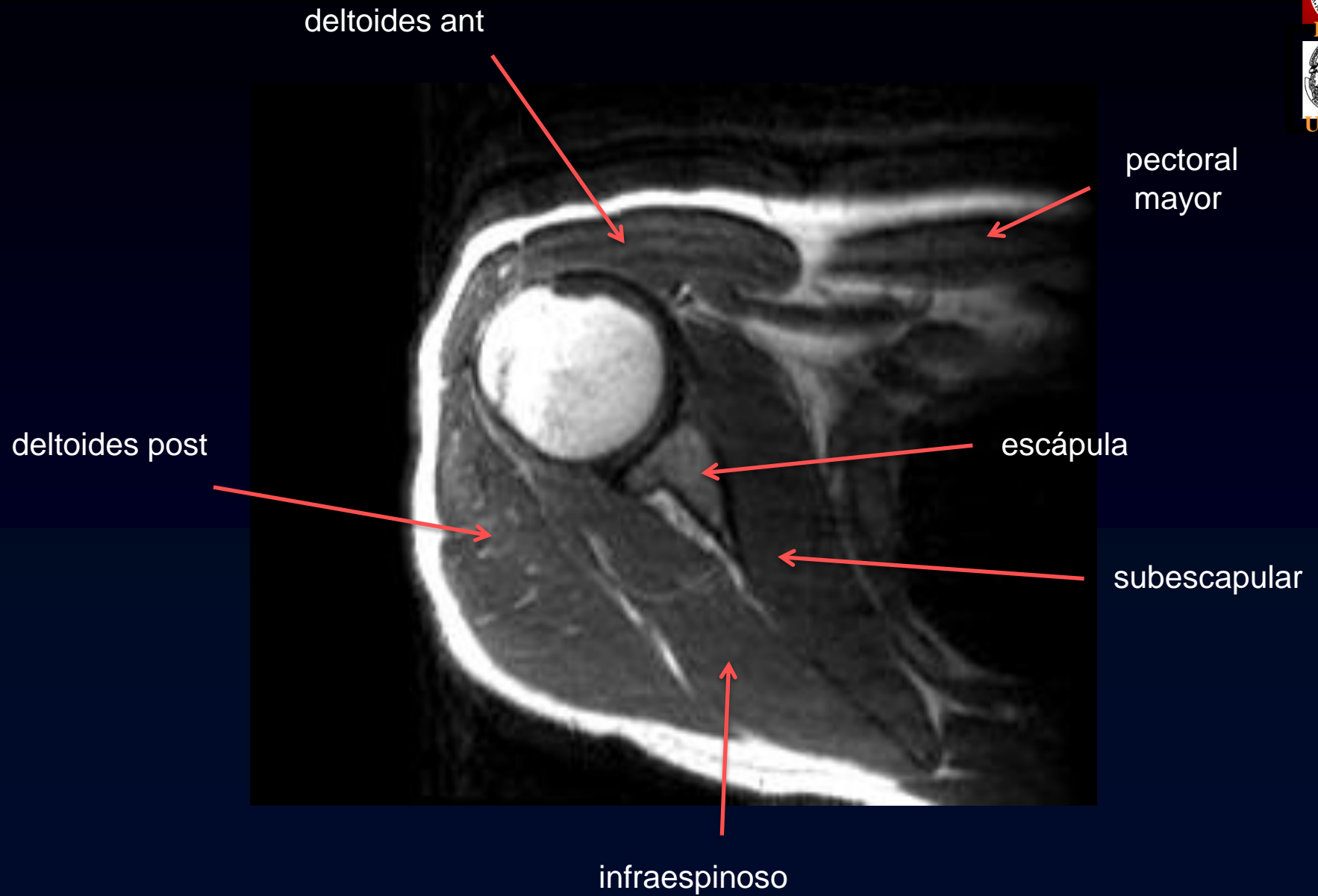

Axial

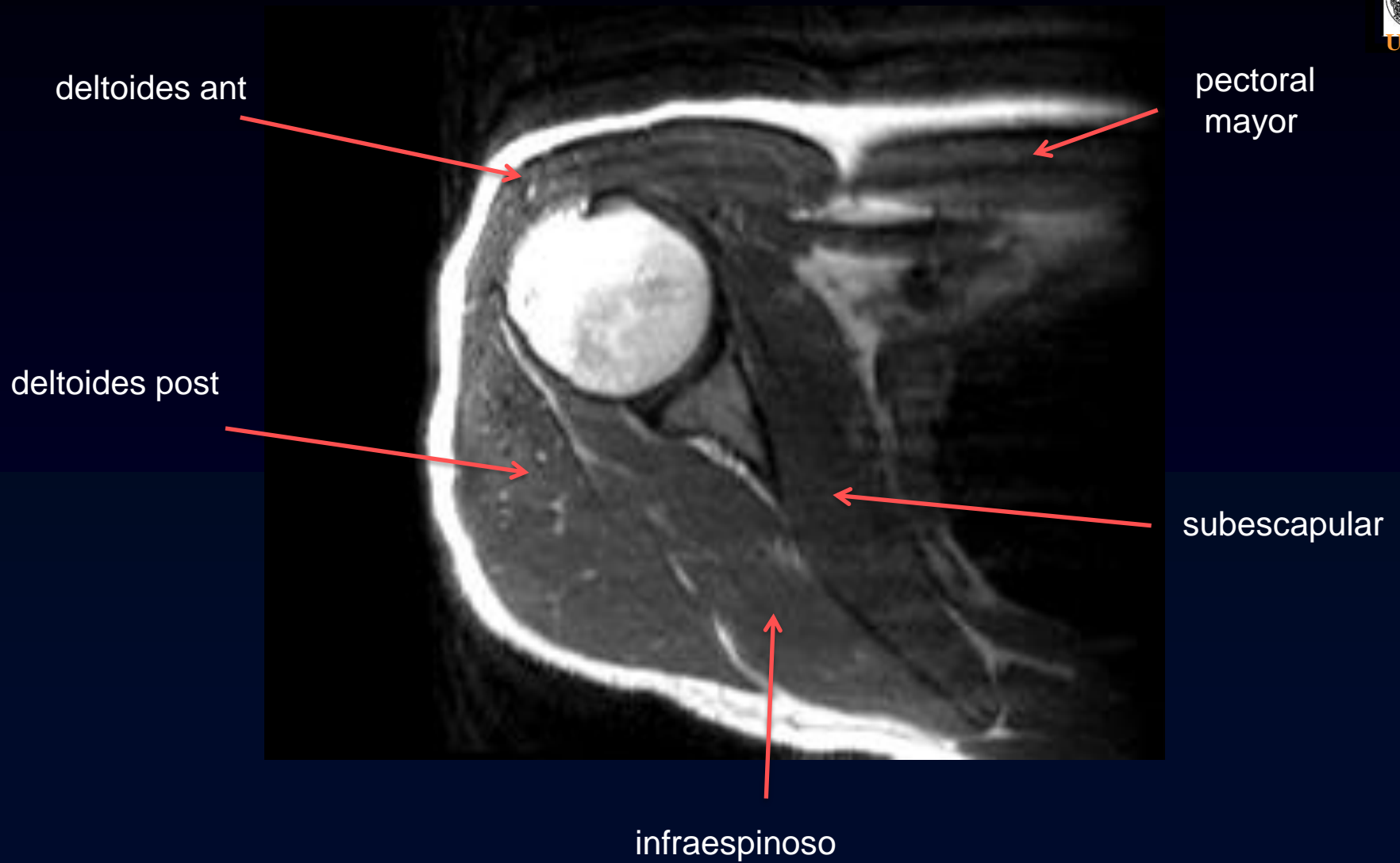

Axial

Rodete  
glenoideo o  
"labrum"  
(posterior)



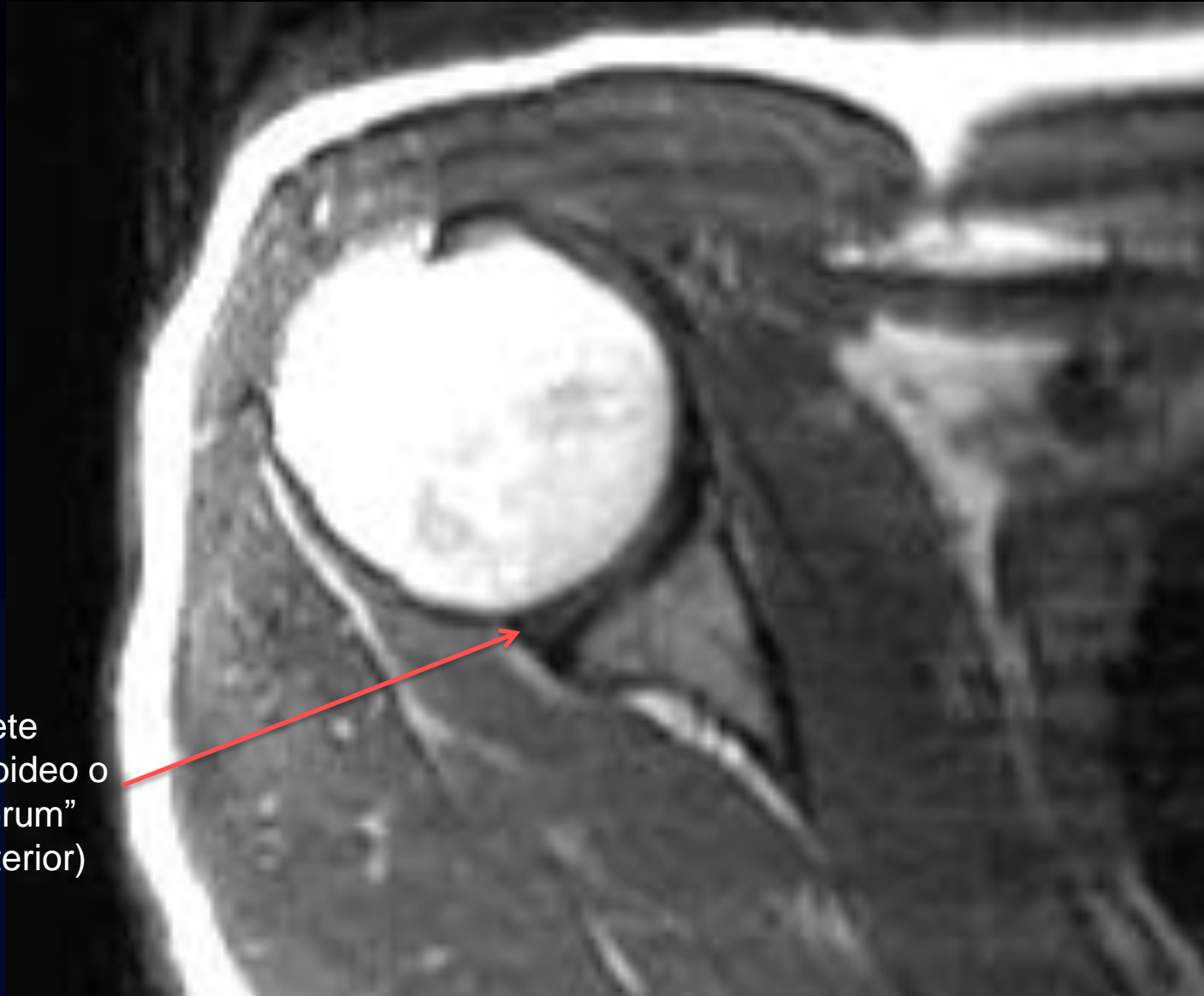

Axial



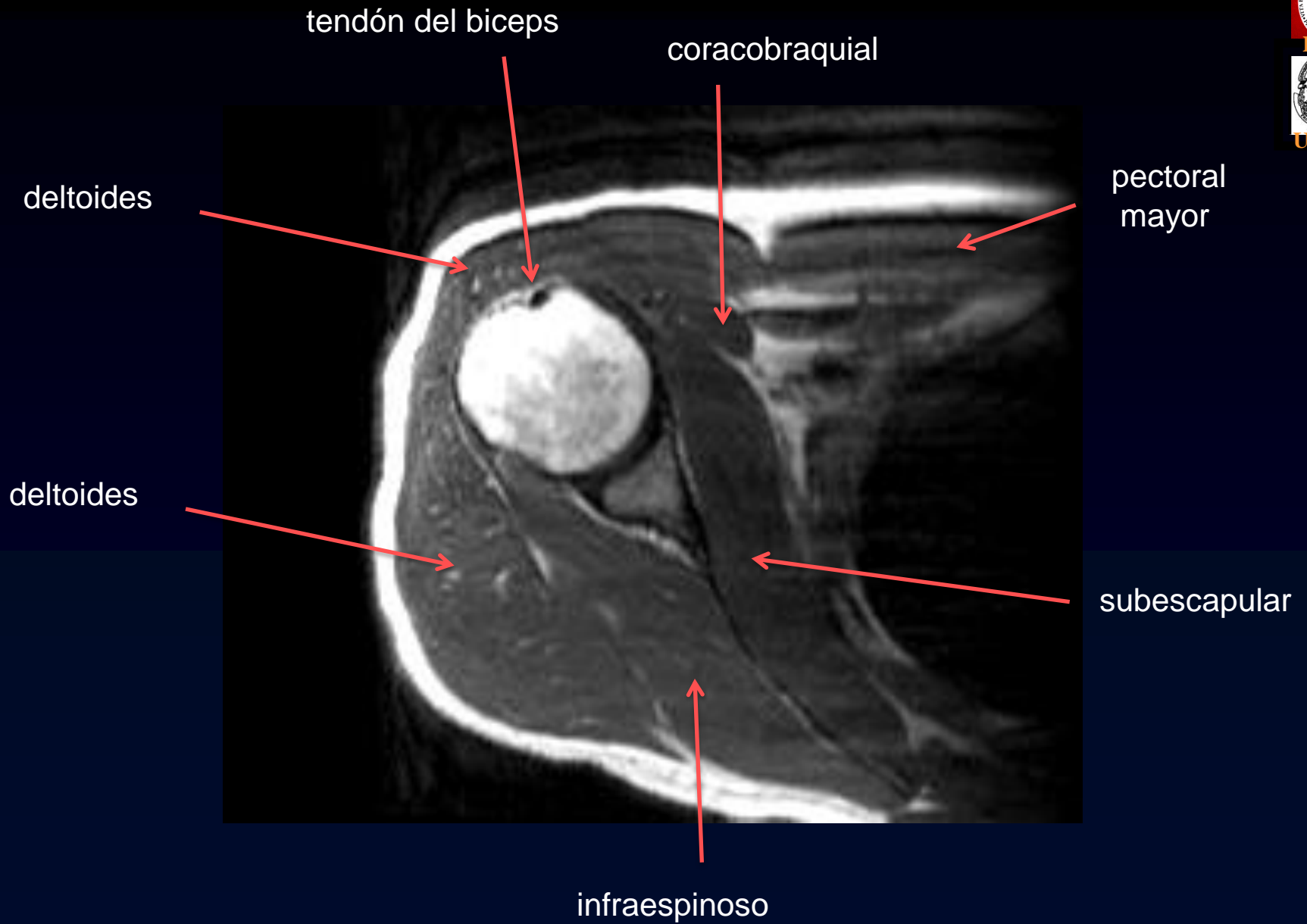

Axial



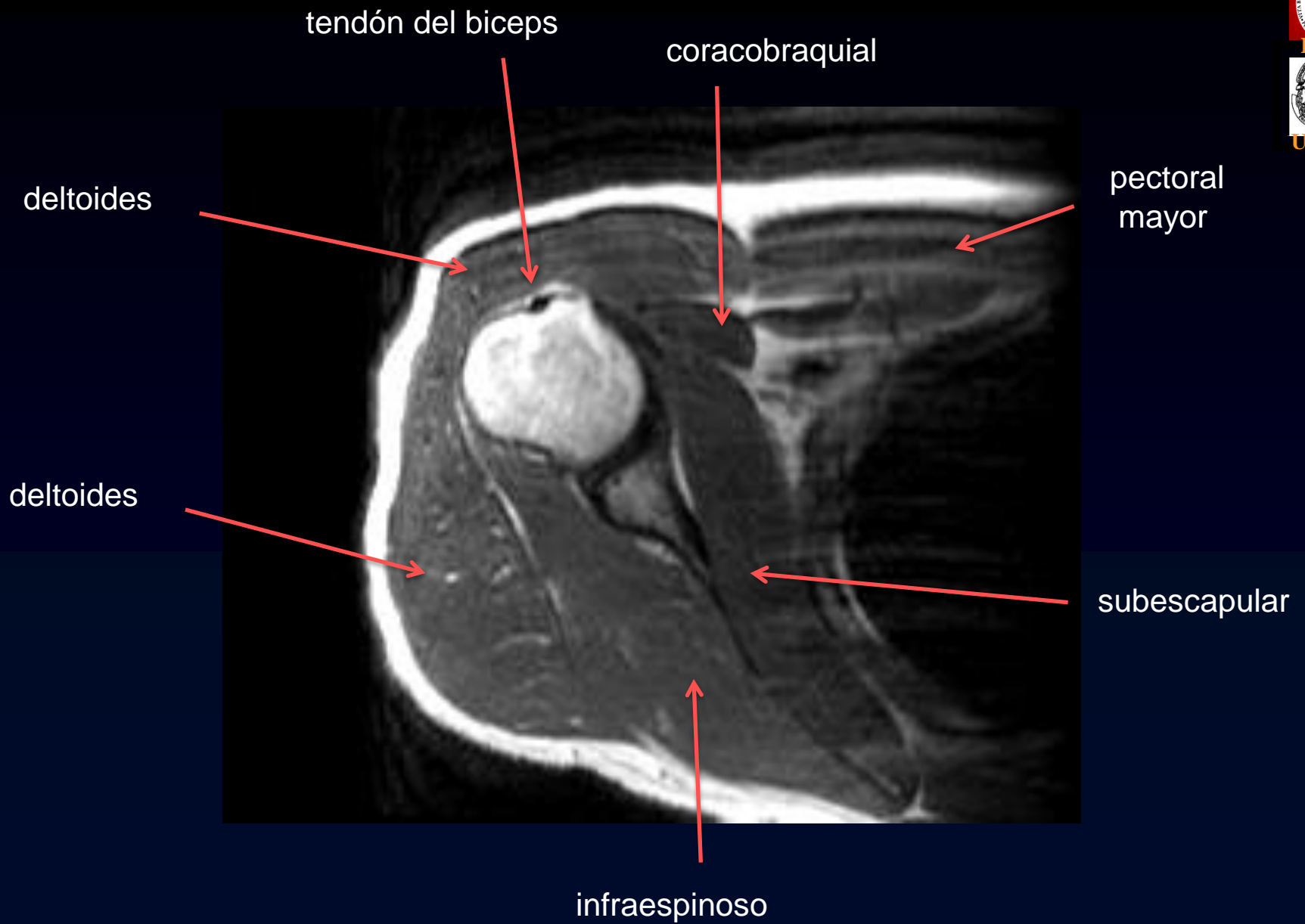

Axial



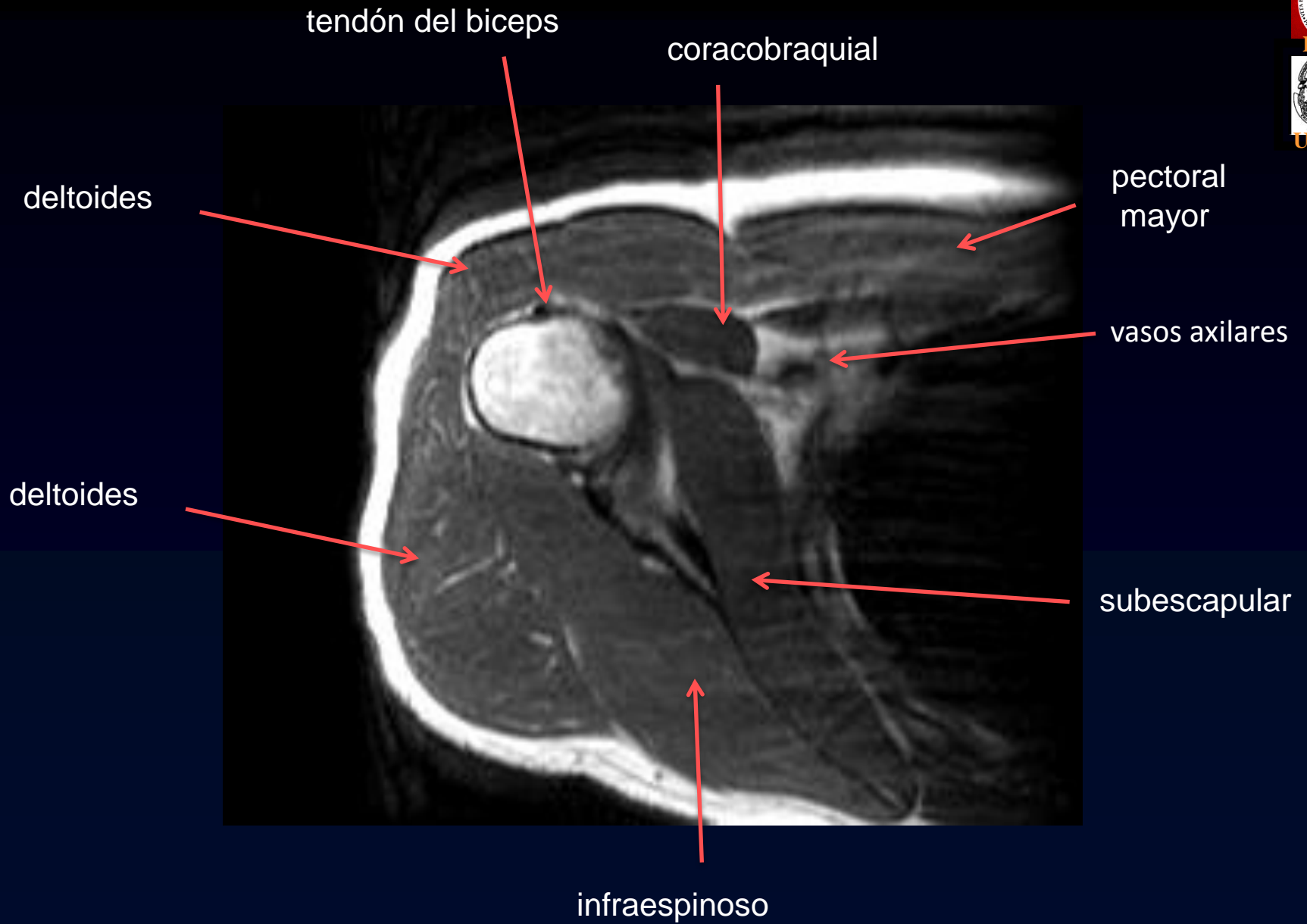

Axial

clavícula

deltoides

deltoides



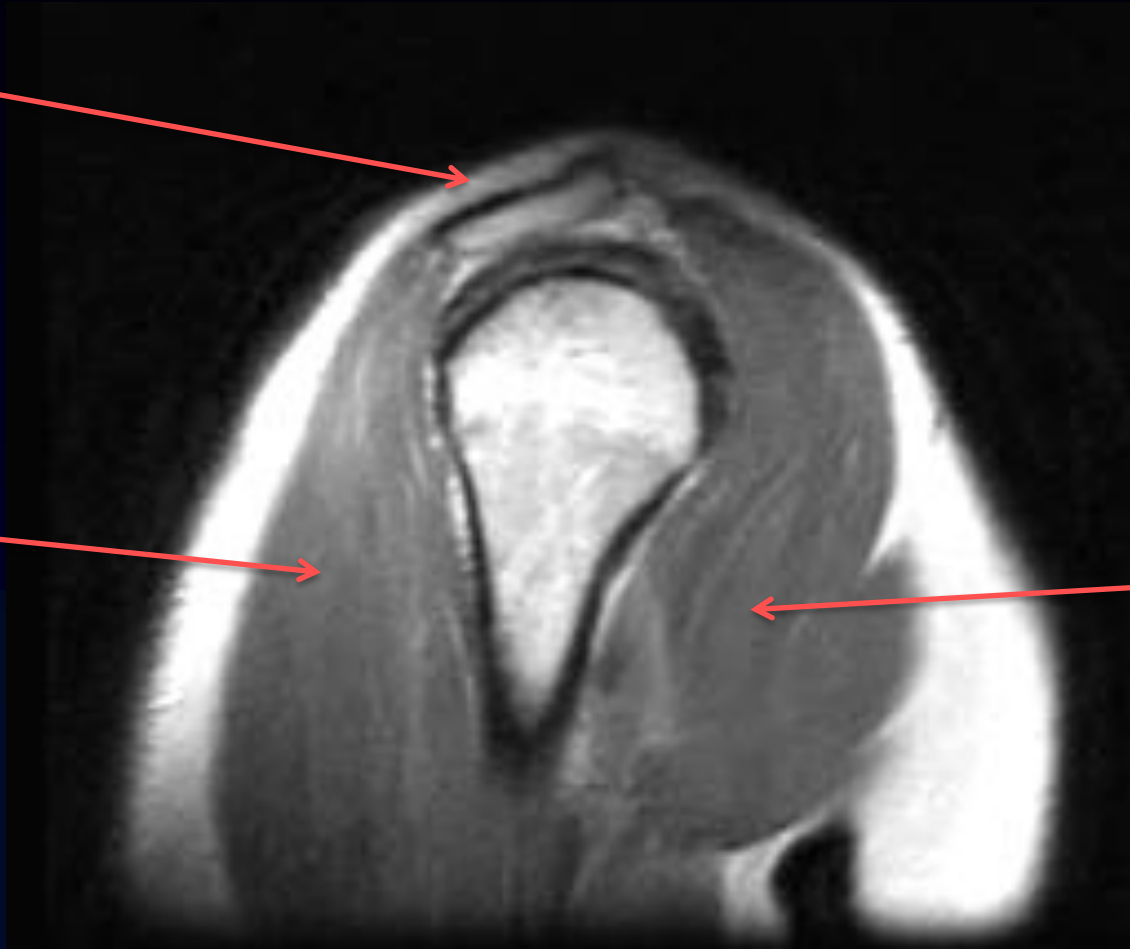

Sagital



clavícula

deltoides

tríceps  
braquial

deltoides

pectoral mayor

bíceps  
braquial

Sagital



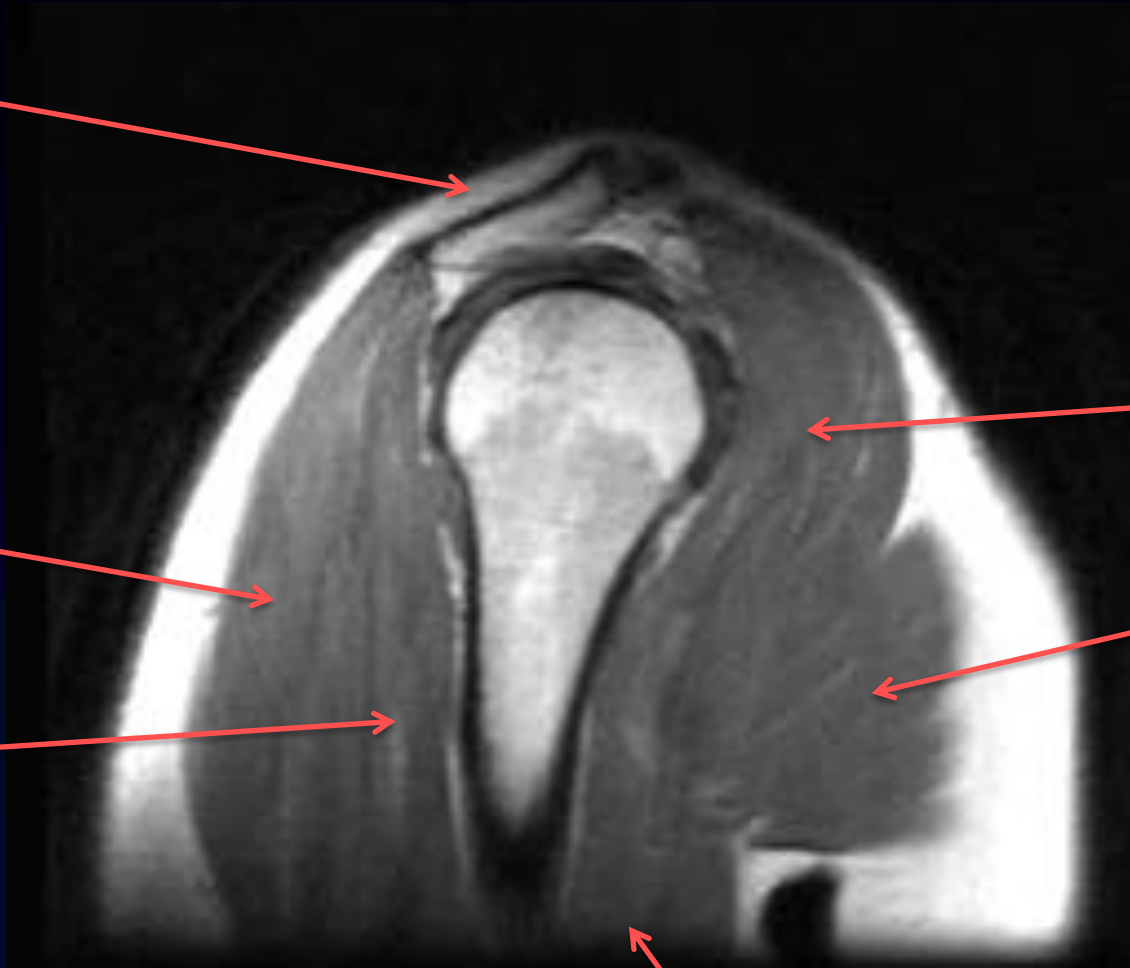

clavícula

deltoides

tríceps  
braquial



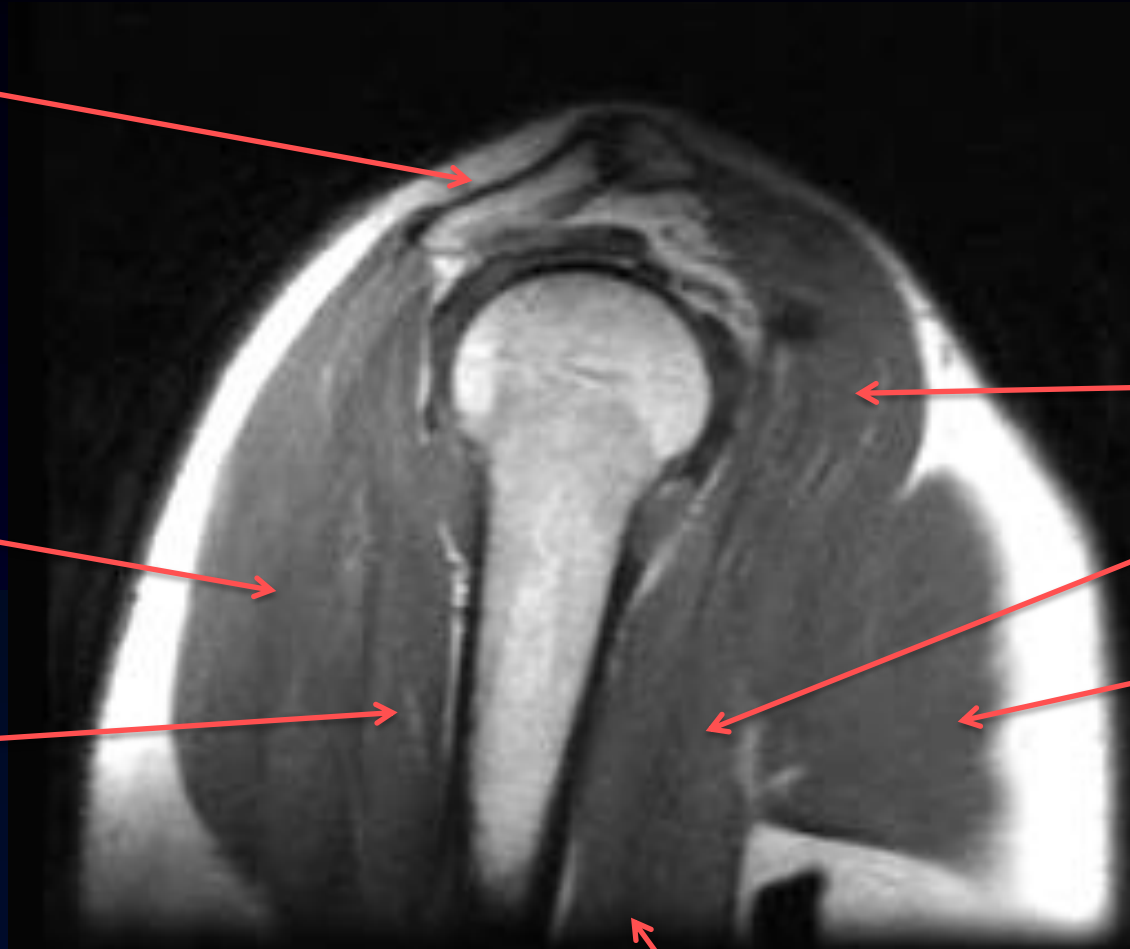

deltoides

coracobraquial

pectoral mayor

bíceps  
braquial

Sagital

acromion

clavícula

deltoides

deltoides

coracobraquial

pectoral  
mayor

tríceps  
braquial

bíceps  
braquial

Sagital



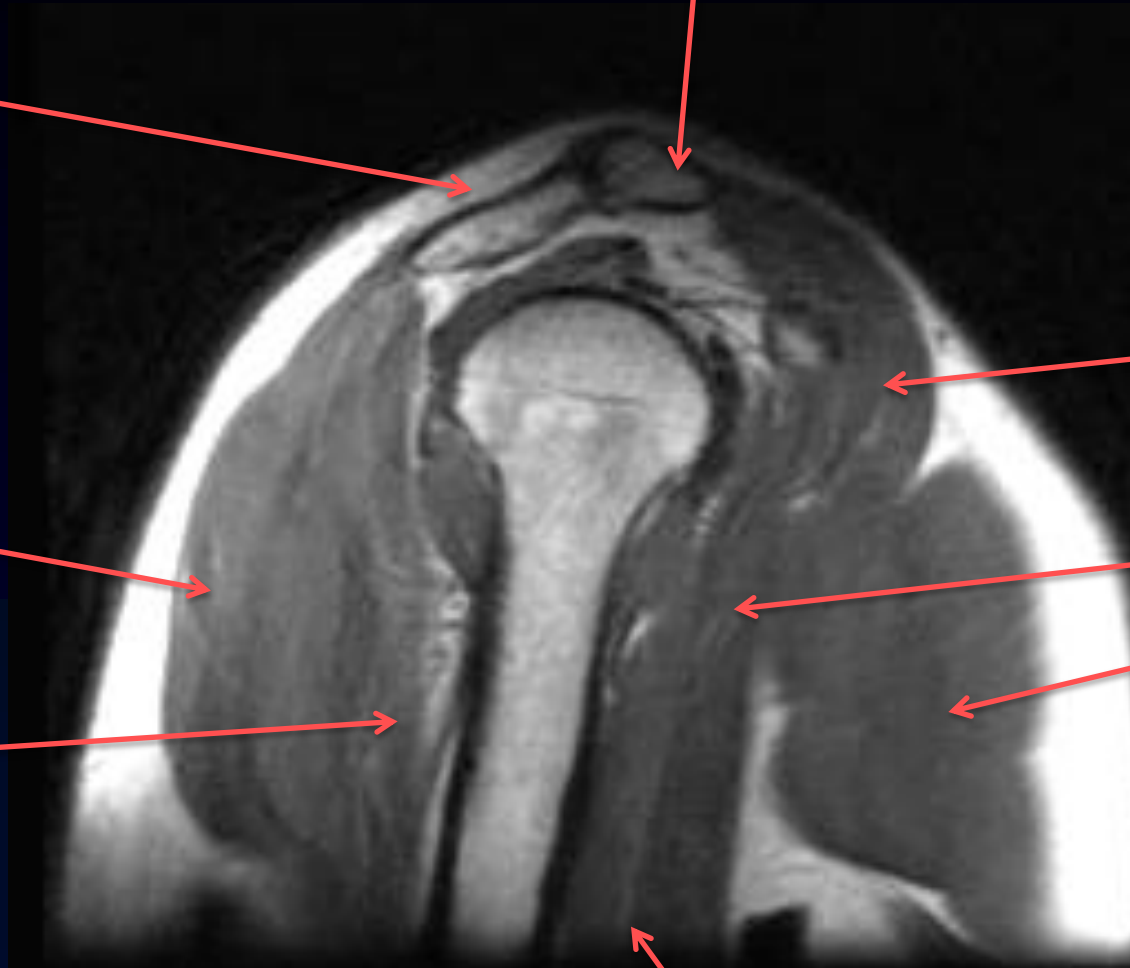

acromion

clavícula

deltoides

deltoides

subescapular

coracobraquial

pectoral mayor

tríceps  
braquial

bíceps  
braquial

Sagital



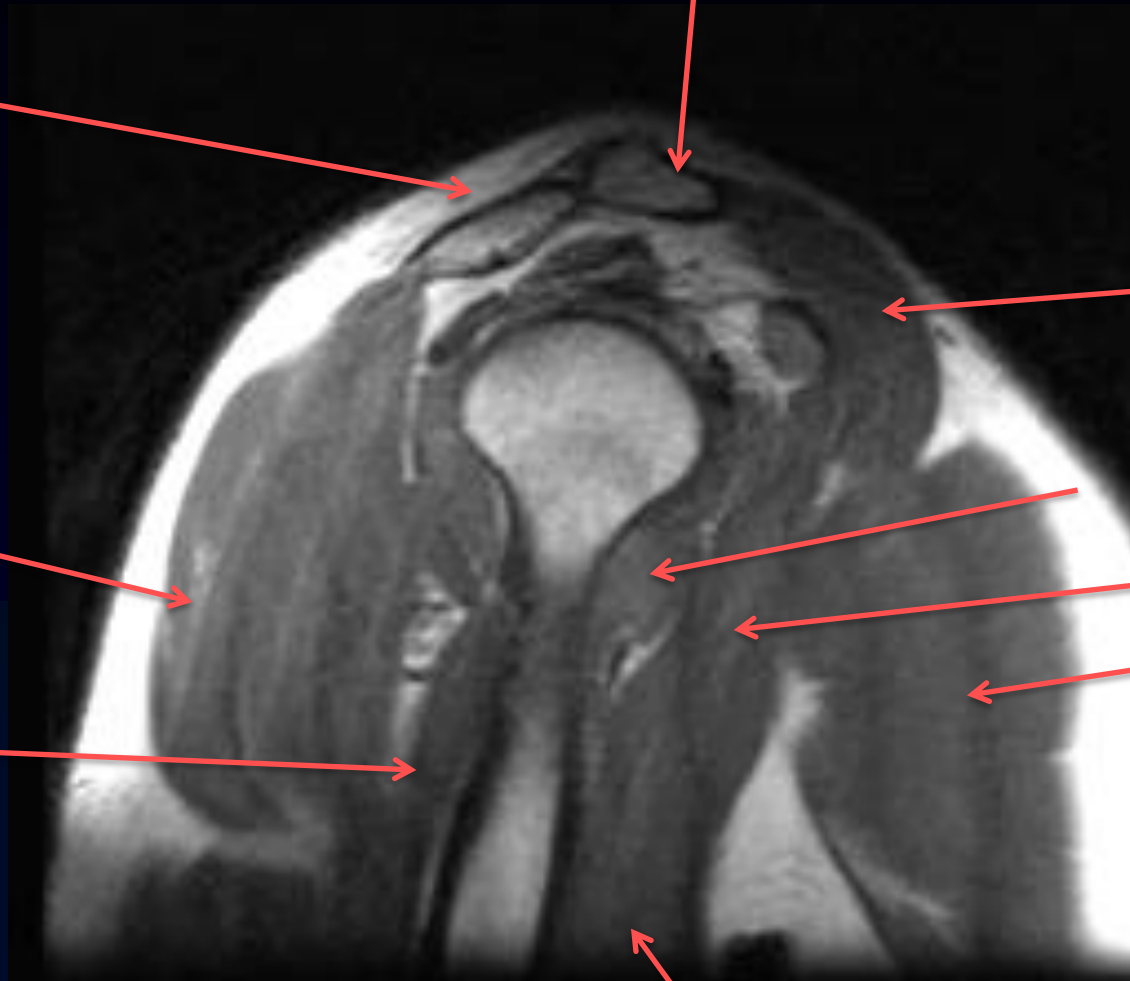

acromion

clavícula

supraespinoso

deltoides

ap.coracoides

subescapular

coracobraquial

pectoral mayor

deltoides

dorsal  
ancho



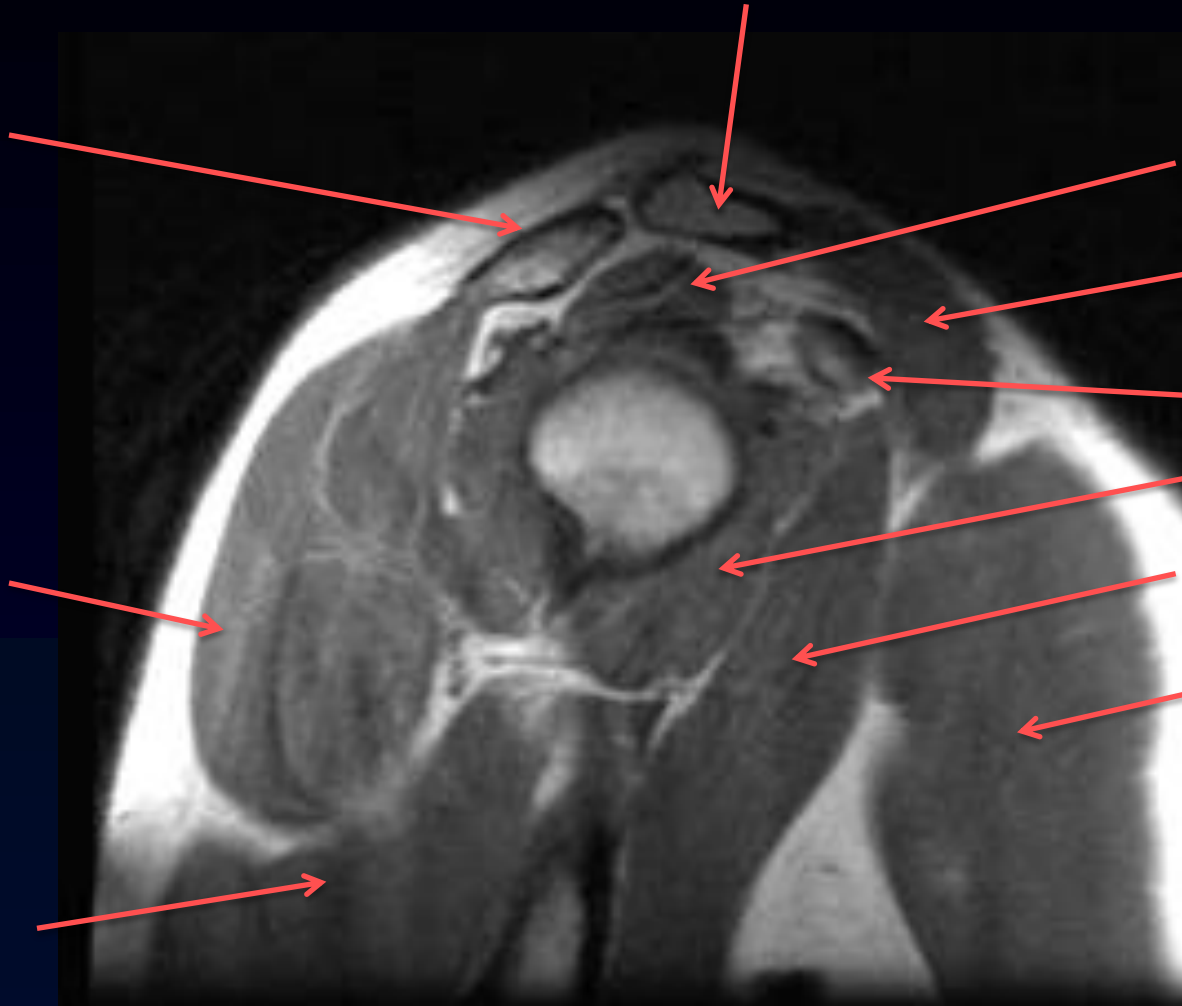

Sagital

acromion

clavícula

supraespinoso

ap.coracoides

redondo  
menor

subescapular

deltoides

coracobraquial

redondo mayor

pectoral mayor

dorsal  
ancho



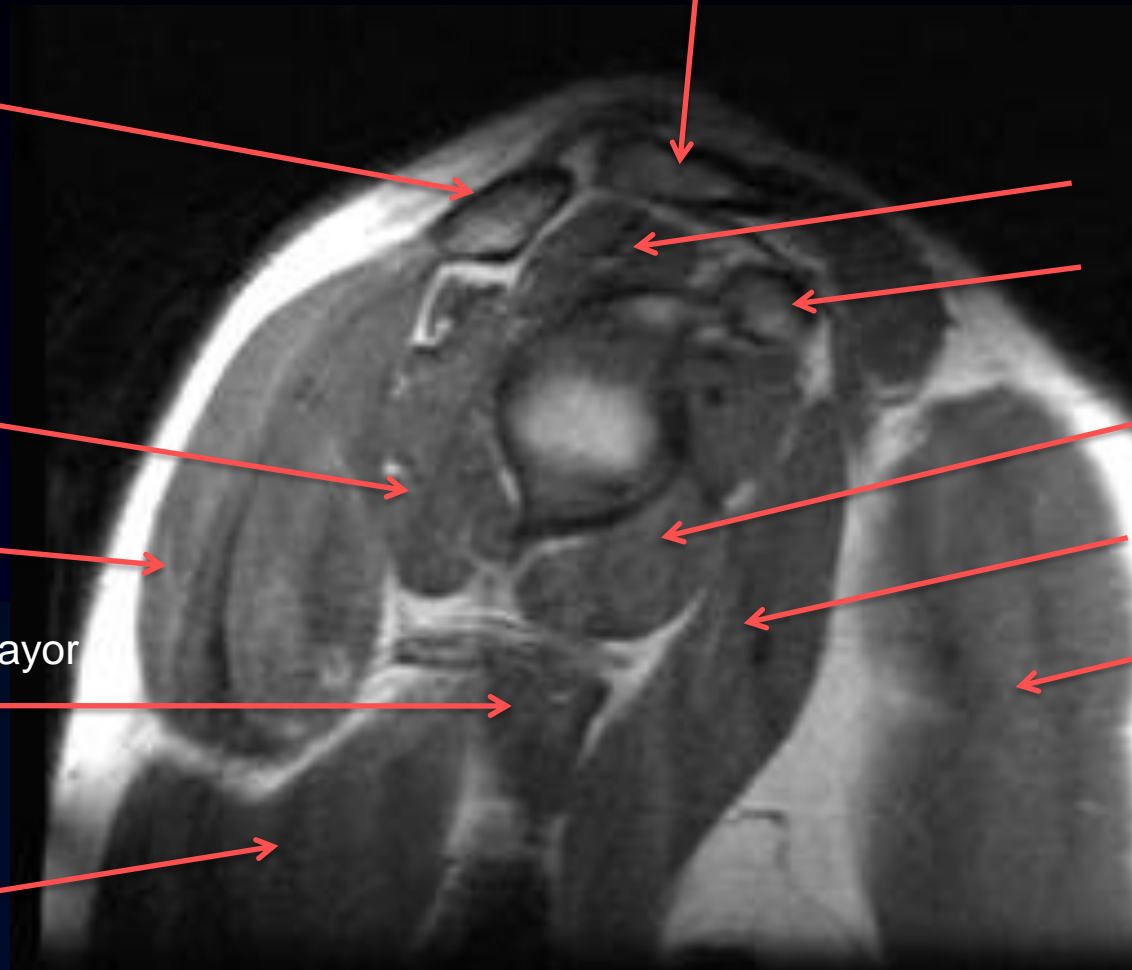

Sagital



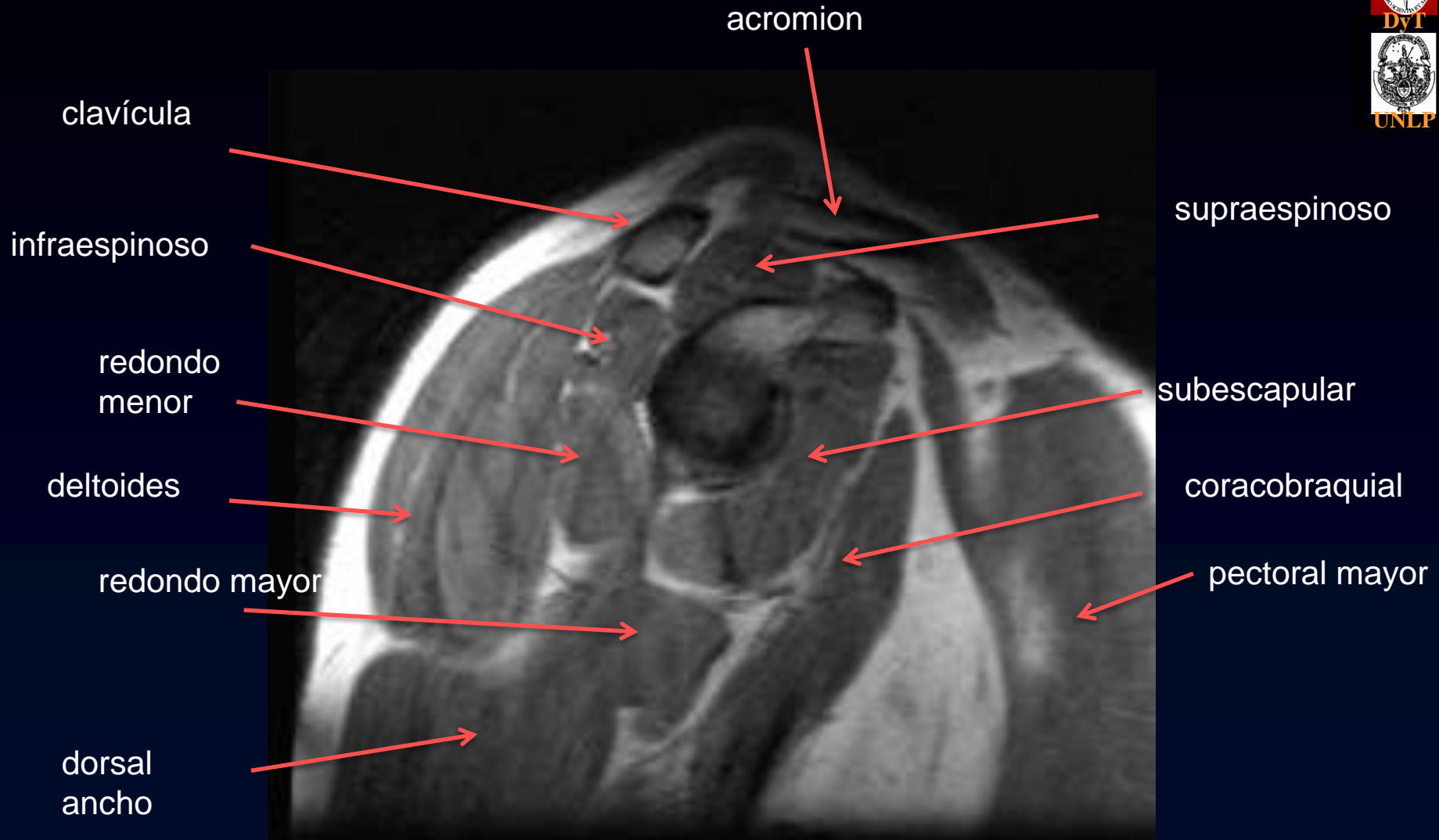

Sagital



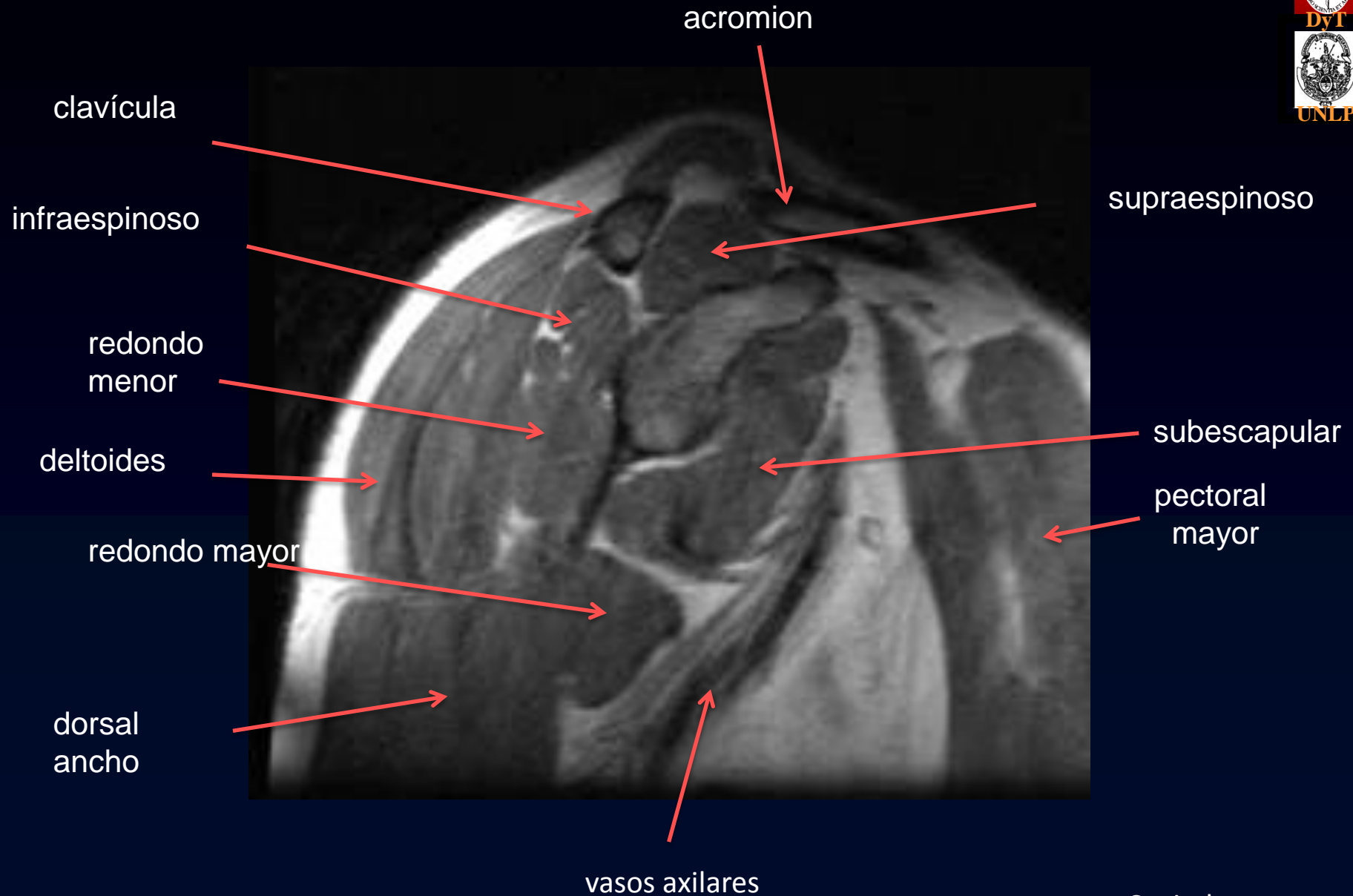

Sagital



infraespinoso

supraespinoso

deltoides

redondo  
menor

deltoides

subescapular

pectoral  
menor

redondo mayor

dorsal  
ancho



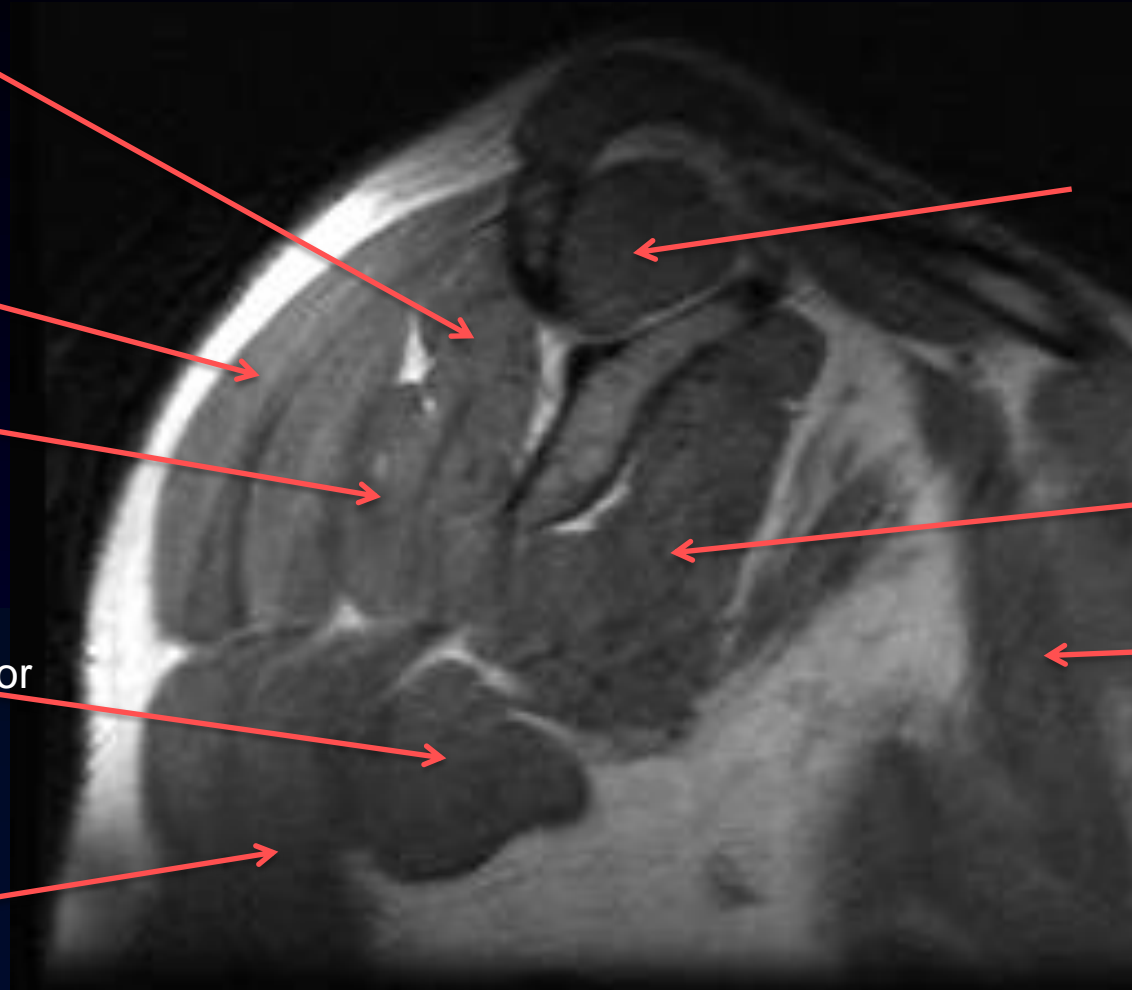

Sagital

**Cátedra de Diagnóstico y Terapéutica por Imágenes**  
**Facultad de Ciencias Médicas**  
**Universidad Nacional de La Plata**

